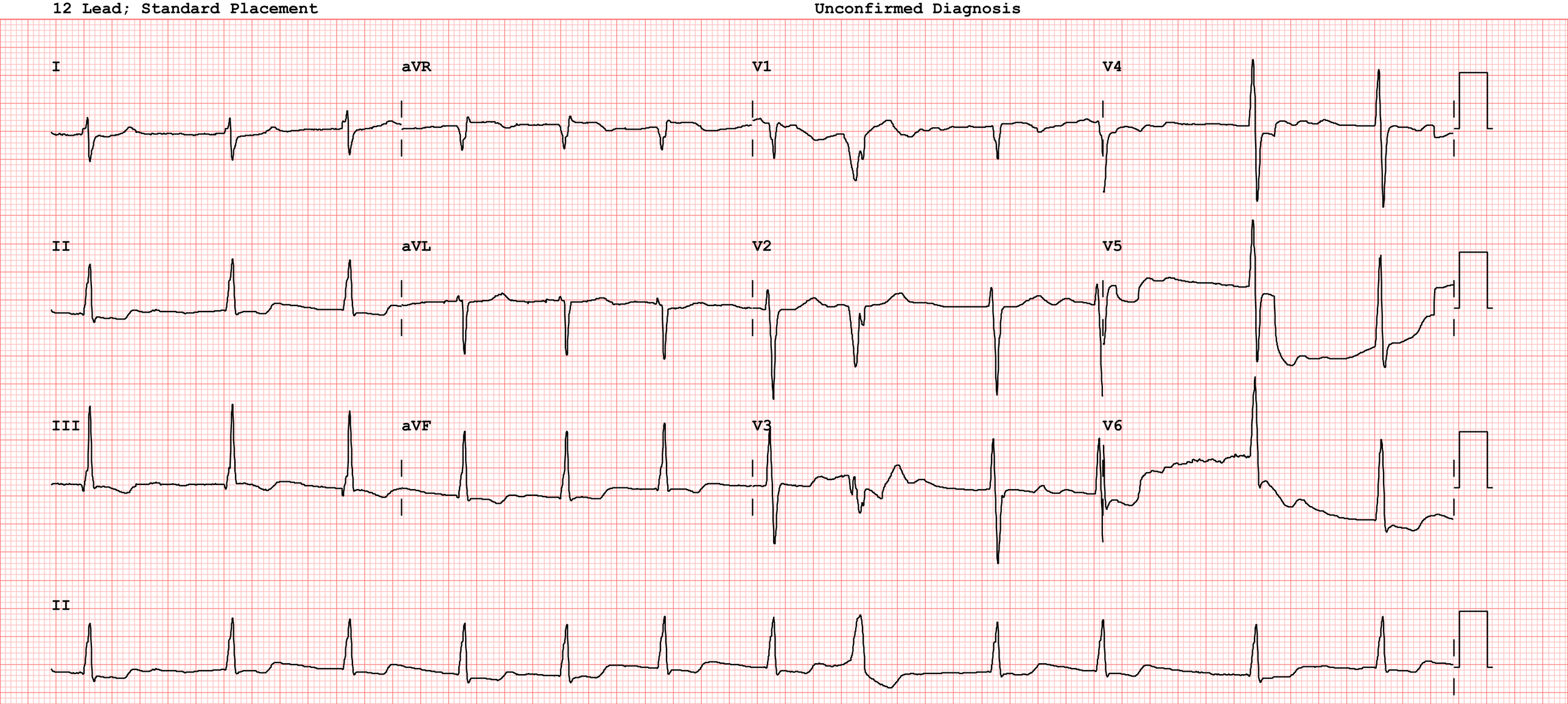
LINGALA RADHALAXMI 25/01/2022 12:09:39

46 Years Female SRINIVASA HEART CENTRE,HNK,WGL.

Rate	72	. ATRIAL FIBRILLATION.....V-rate 55- 86, irreg A-activity
RR	833	. VENTRICULAR PREMATURE COMPLEX.....V complex w/ short R-R interval
PR		. NONSPECIFIC INTRAVENTRICULAR CONDUCTION DELAY.....QRSd >115mS, not LBBB/RBBB
QRSD	117	. REPOL ABNRM SUGGESTS ISCHEMIA, DIFFUSE LEADS.....ST-T neg, ant/lat/inf
QT	405	. BASELINE WANDER IN LEAD(S) V5,V6
QTcB	444	
QTcF	430	
--AXIS--		
P		
QRS	98	
T	-48	

- ABNORMAL ECG -

12 Lead; Standard Placement Unconfirmed Diagnosis



Device: Speed: 25 mm/sec Limb: 10 mm/mV Chest: 10.0 mm/mV F 60~ 0.15-150 Hz 100B CL P?